



PATIENT PRESENTING CLINICAL SIGNS

Blue Shuman History: Intermittent anorexia and diarrhea past year. Treated for UTI.

SPECIES Physical Examination: N/A.

Canine Urinalysis: N/A.

CBC: Normal.

BREED Serum Biochemistry: Normal.

Saluki Radiographic Findings: N/A.

SEX

Intact Male

ULTRASONOGRAPHIC EXAMINATION OF THE ABDOMEN

AGE

Urinary System

5 years Full urinary bladder with normal thickness and appearance of the wall. Normal anechoic urine with no sediment or uroliths evident.

WEIGHT

Normal trigone area, proximal urethra, and iliac blood vessels.

52 #

Normal iliac lymph nodes. Ureters not visualized.

INTERPRETED BY

Normal renal size (left 7.3 cm, right 6.2 cm), echogenic appearance, cortico-medullary differentiation, blood flow, pelvis, and capsule.

Remo Lobetti, BVSc,
MMedVet (Med), PhD, Dipl.
ECVIM

Reproductive System

Normal size and appearance of the prostate.

IMAGING PERFORMED BY

Adrenal Glands

Dr Jack Reese, DVM

Right adrenal – normal shape, echogenic appearance, position, and size (0.5 cm).

HOSPITAL NAME

Left adrenal – not visualized.

Willow Run Veterinary
Clinic

Spleen

REFERRING VET

Normal size and echogenic appearance. Smooth homogenous parenchyma, regular capsule, and normal vasculature. No evidence of inflammatory, neoplastic, infarction, or infiltrative changes noted.

Dr Jessica Latham, VMD

Liver

INVOICE

Normal size, echogenic appearance, and portal markings. No nodules or masses evident. Full gall bladder containing normal anechoic bile. Normal thickness and echogenic appearance of the gall bladder wall. Normal bile duct.

303163

DATE

8/4/22



PATIENT *Gastrointestinal*

Blue Shuman Normal appearance of the stomach, duodenum, ileo-cecal junction, and colon with no loss of layering, normal wall thickness and peristaltic activity, and no distension of the lumen. Prominent hypoechoic appearance of the submucosal layer of the small intestine with no thickening, loss of layering, or distension of the lumen.

SPECIES

Canine

Pancreas

BREED

Saluki

Normal size and echogenic appearance. Regular capsule. Normal echogenic appearance of the mesentery and fat surrounding the pancreas.

SEX

Intact Male

Free Abdomen

No mesenteric lymphadenomegaly.
No ascites.

AGE

5 years

ULTRASONOGRAPHIC FINDINGS

Primary Findings:

WEIGHT

52 #

- Enteropathy.

Secondary Findings:

- None.

INTERPRETED BY

Remo Lobetti, BVSc,
MMedVet (Med), PhD, Dipl.
ECVIM

INTERPRETATION OF THE FINDINGS & FURTHER RECOMMENDATIONS

Although the appearance of the small intestine may be an incidental finding, with the history, inflammatory bowel disease, dietary hypersensitivity, and parasitic enteritis (helminths, protozoa) needs to be considered.

IMAGING PERFORMED BY

Dr Jack Reese, DVM

Further assessment would be fecal analysis, cobalamin assay, and endoscopy of the upper GI tract with biopsies.

HOSPITAL NAME

Willow Run Veterinary
Clinic

Specific therapy would be dependent on an etiological diagnosis.

REFERRING VET

Dr Jessica Latham, VMD

INVOICE

303163

DATE

8/4/22



PATIENT

Blue Shuman

SPECIES

Canine

BREED

Saluki

SEX

Intact Male

AGE

5 years

WEIGHT

52 #

INTERPRETED BY

Remo Lobetti, BVSc,
MMedVet (Med), PhD, Dipl.
ECVIM

IMAGING PERFORMED BY

Dr Jack Reese, DVM

HOSPITAL NAME

Willow Run Veterinary
Clinic

REFERRING VET

Dr Jessica Latham, VMD

IMAGES

Small intestine



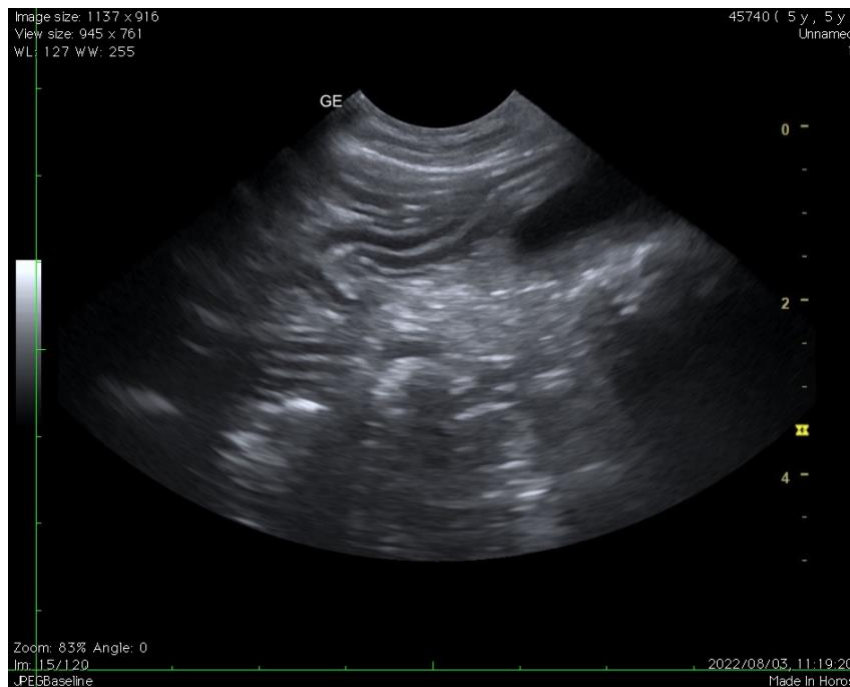

The information and recommendations provided are based on the images presented by the referring veterinarian. No evaluation can be communicated regarding pathology that was not visible in the image/video clips provided.

Thank you for this referral. If the clinical or image interpretation does not parallel your findings or if I can be of any further assistance, please contact me.

Remo Lobetti, BVSc, MMedVet (Med), PhD, Dipl. ECVIM (Internal Medicine)
rlobetti@mweb.co.za

INVOICE

303163

DATE

8/4/22